AYIN EKG'si...



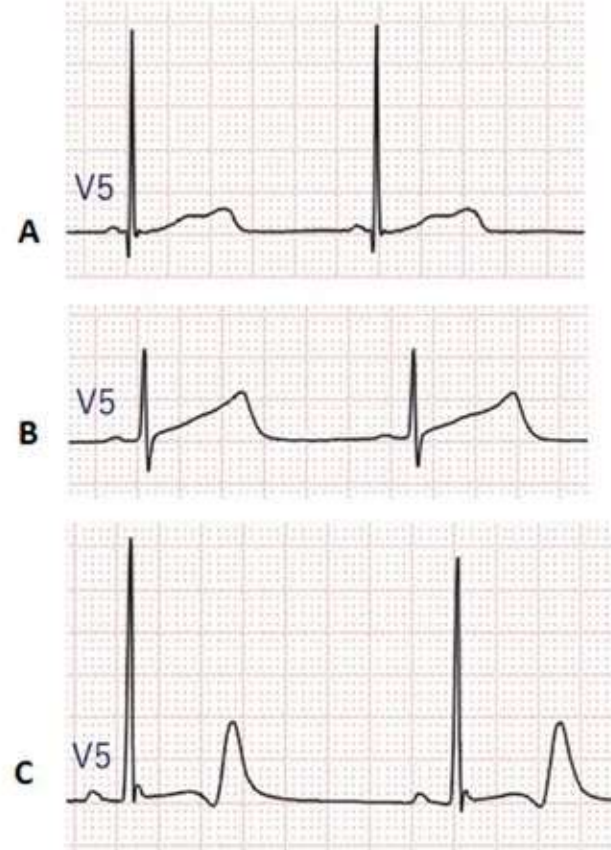

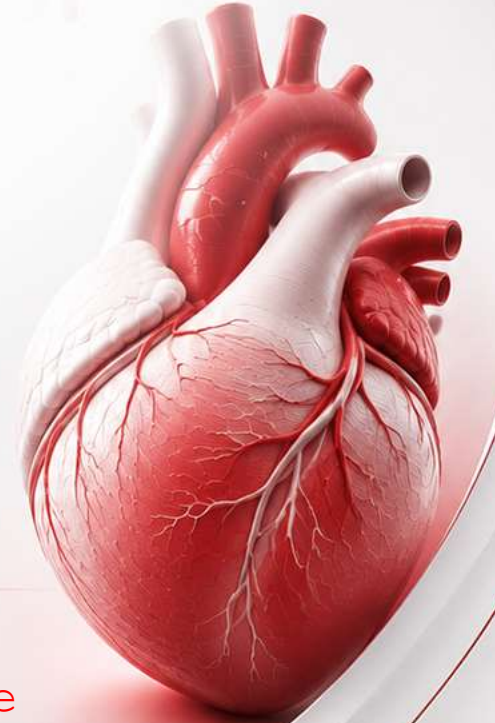

"When dealing with a possible case of long QT syndrome, one does not measure the QT interval, one looks at it"
Peter J. Schwartz

''Prolanged'' vs ''delayed'' repolarisation



	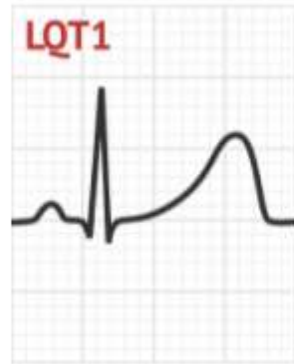 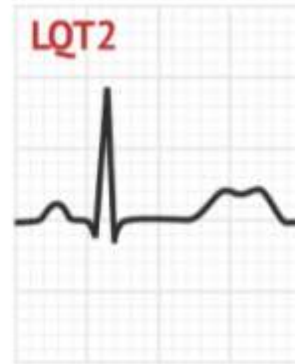 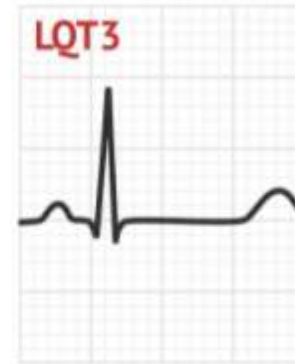 LQT1	LQT2	LQT3
ECG Morphology	Broad T waves	Bifid T waves	Late T waves
Trigger	Exertion, fright, swimming	Auditory	Sleep / rest



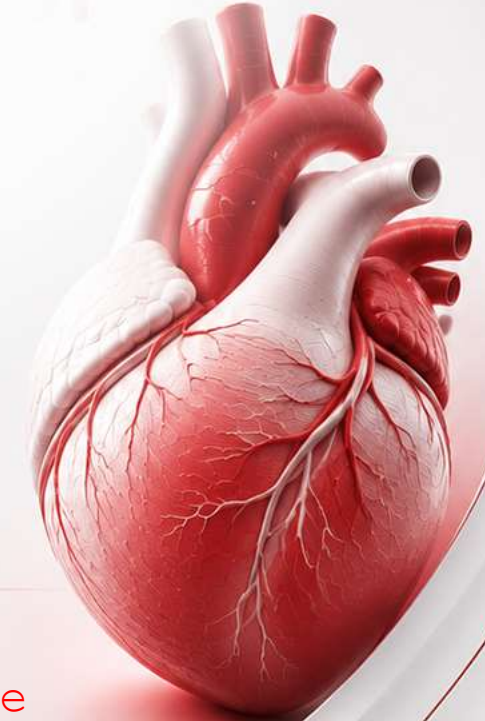

"When dealing with a possible case of long QT syndrome, one does not measure the QT interval, one looks at it"
Peter J. Schwartz