

AYIN ANKET SORUSU



Bu hastada pacemaker gerekir mi ?



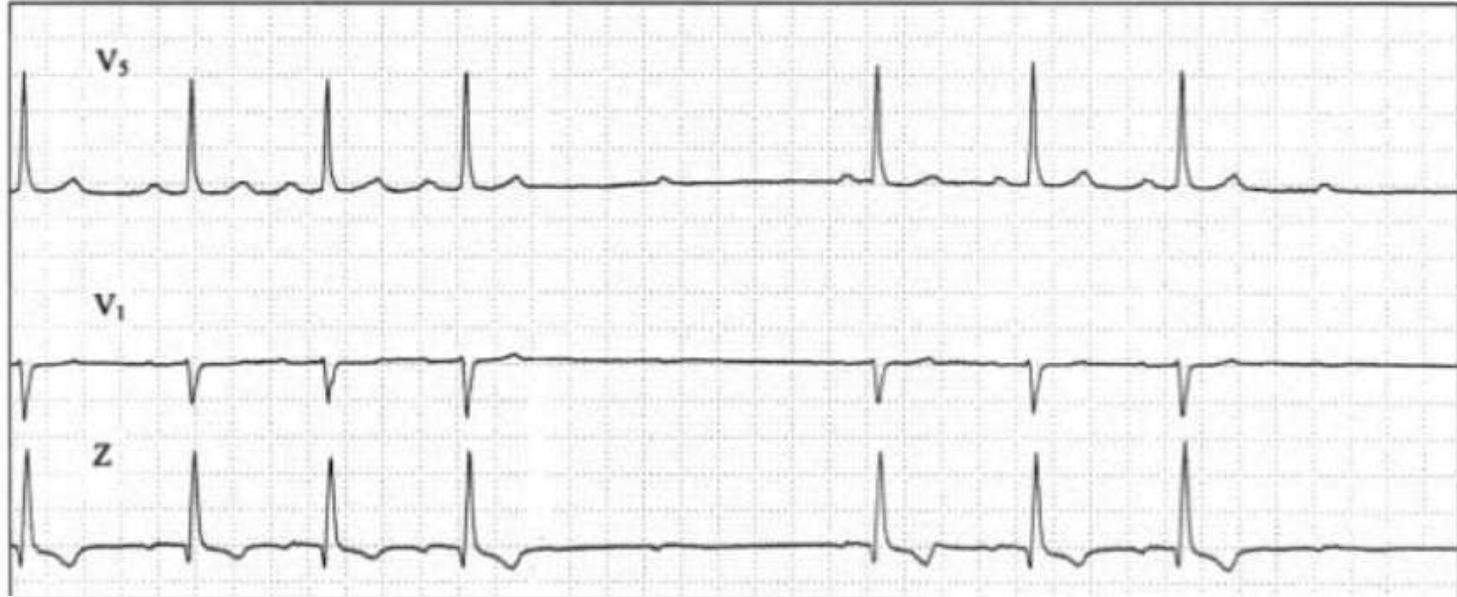

This tracing shows blocked P waves with no appreciable lengthening of the PR interval in the conducted beats. Is a pacemaker indicated?

Your Peers Chose:

Yes	33%
☒ No	67%

